Before & After







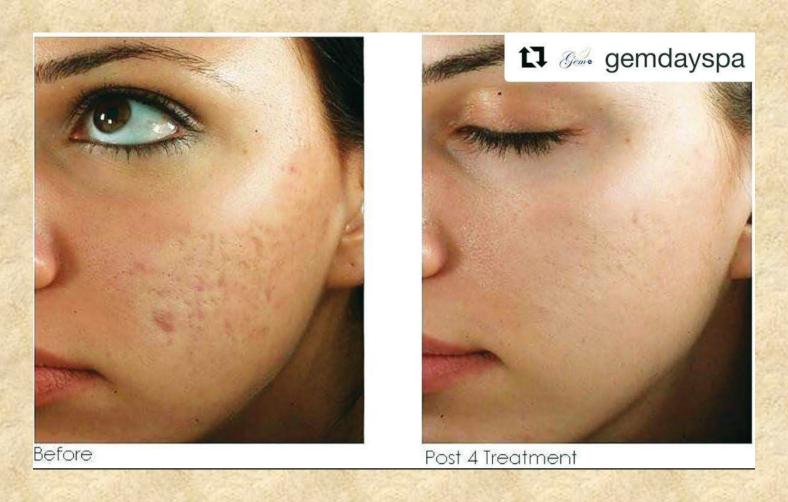

Before and After 4 Monthly Procell Treatments

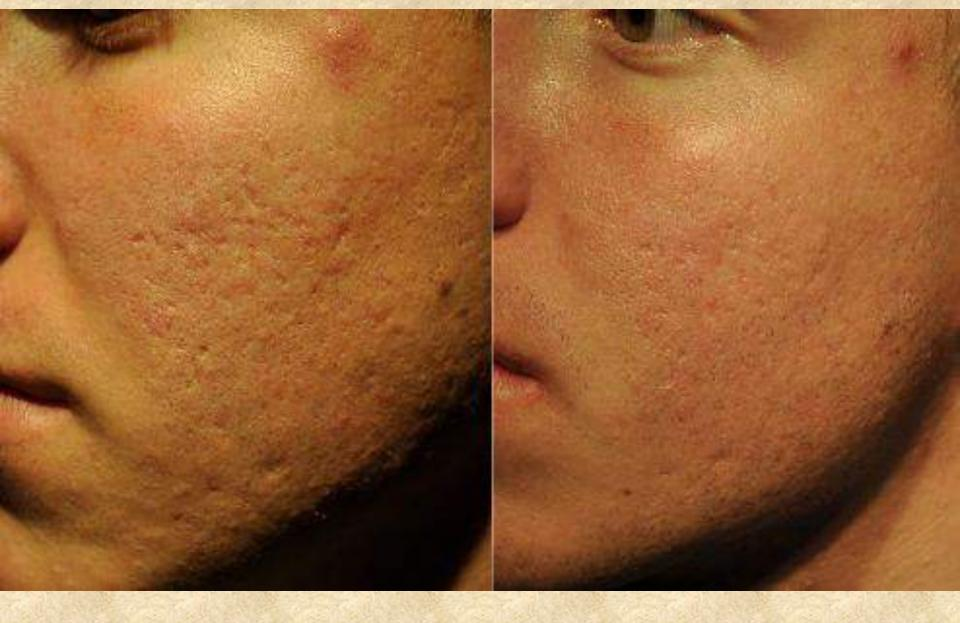

Before and After 4 Monthly Procell Treatments

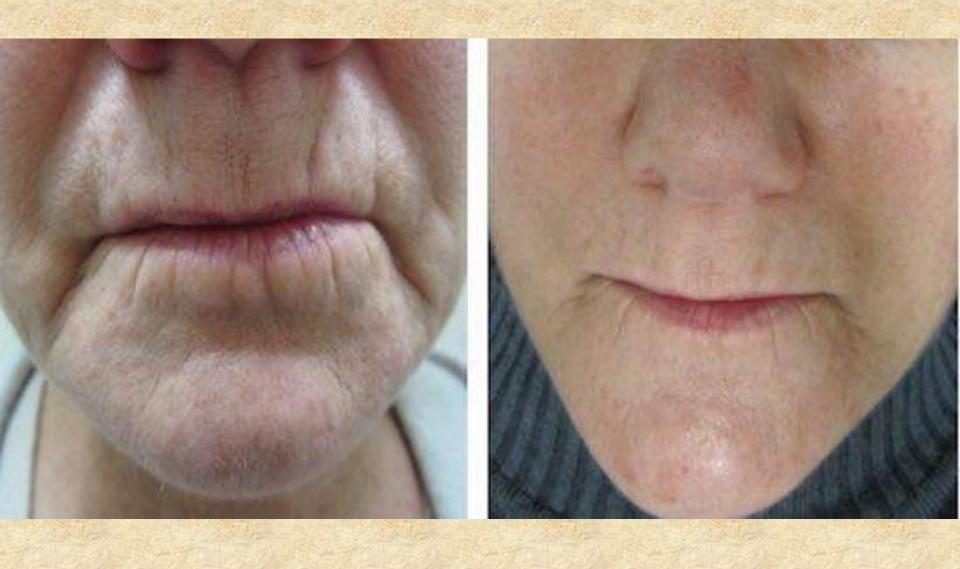

Before and After 6 Monthly Procell Treatments

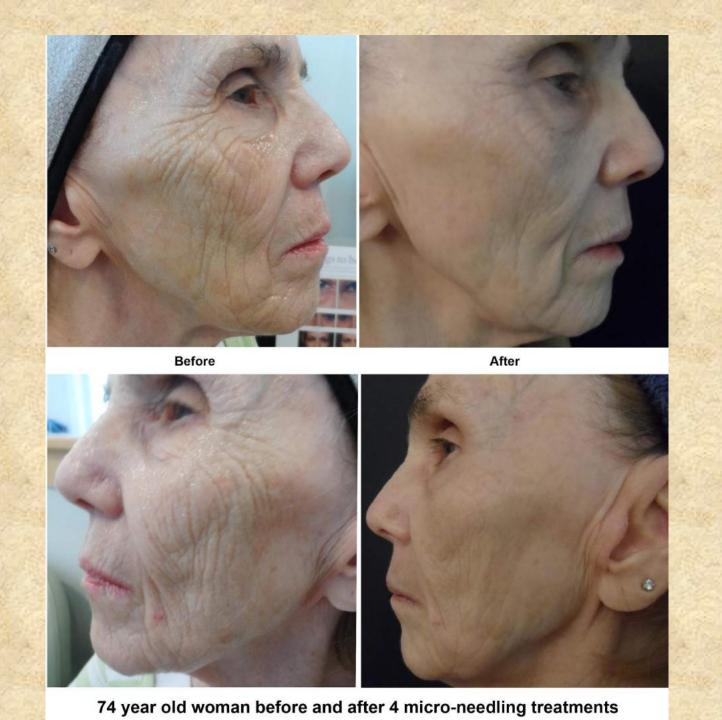

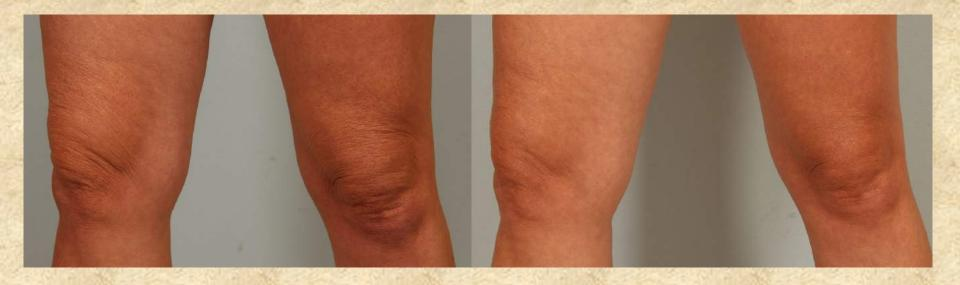

45 year old before treatment with tapping type microneedling device with topical uncrosslinked HA applied immediately post treament.

3 weeks following a single treatment.

Note significant improvement in skin texture and tone.

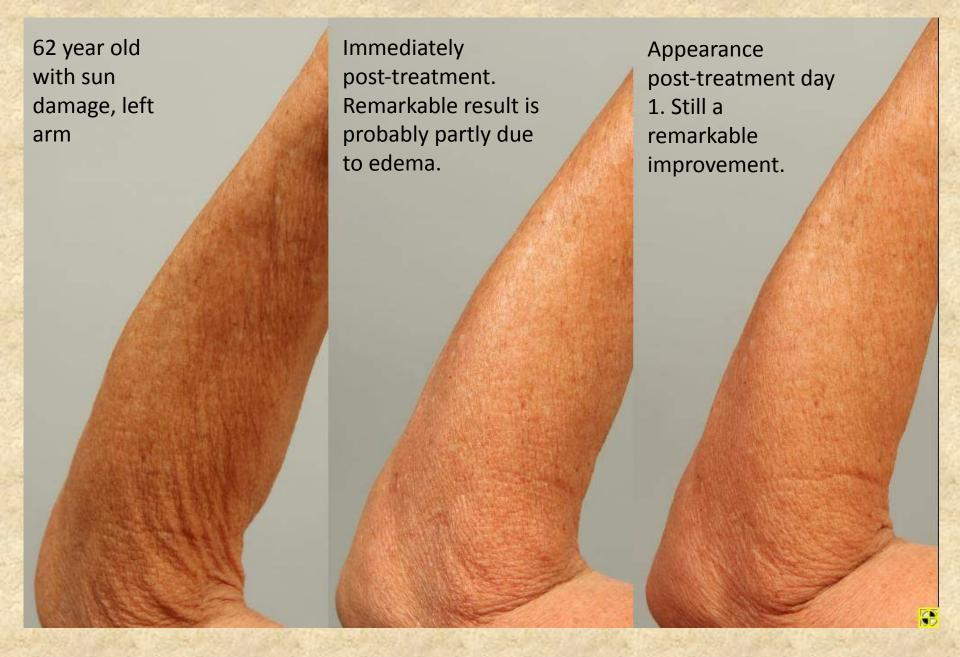

Photos Courtesy of Diane I. Duncan, M.D. Ft Collins, CO

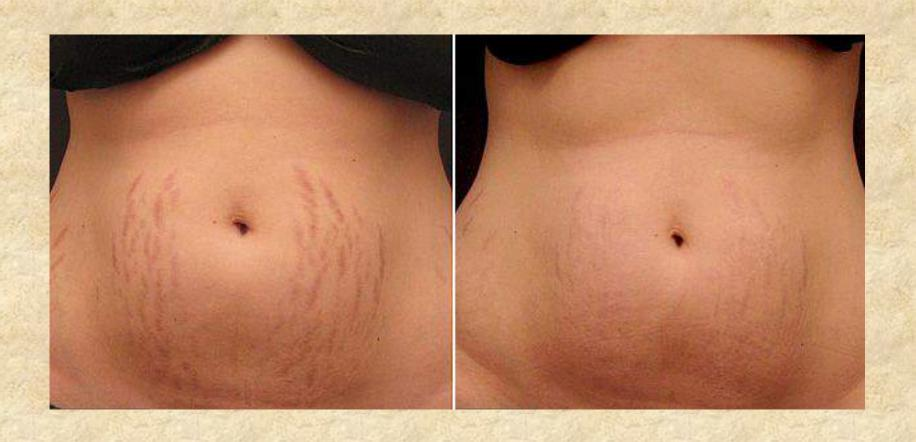

Before & After 6 Procell Treatments
Photos Courtesy of Lavish Laser – New York, NY

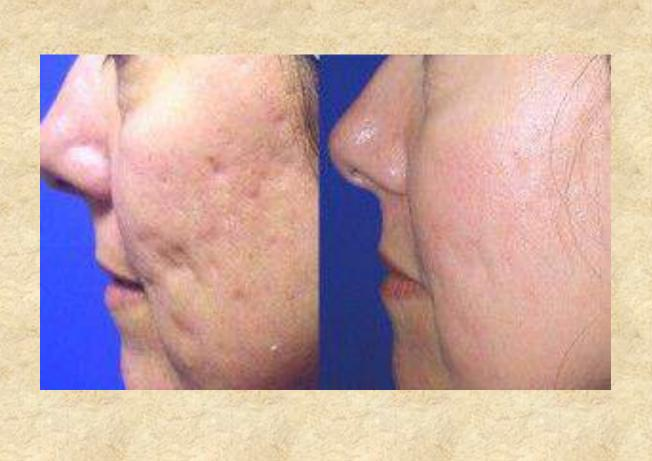

Before & After 6 Procell Treatments
Photos Courtesy of Lavish Laser – New York, NY

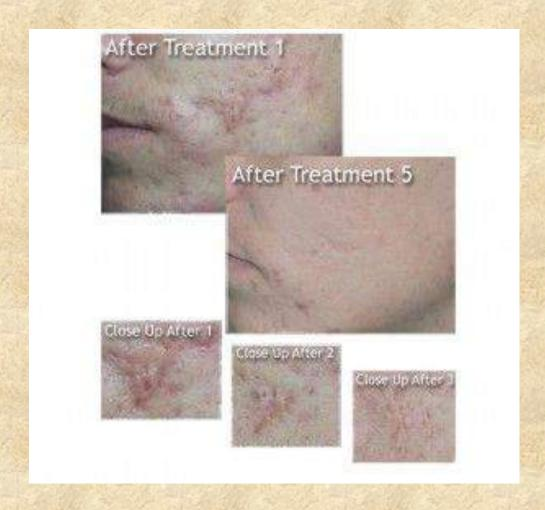

Before & After 5 Procell Microneedling Treatments Photos Courtesy of Lavish Laser – New York, NY

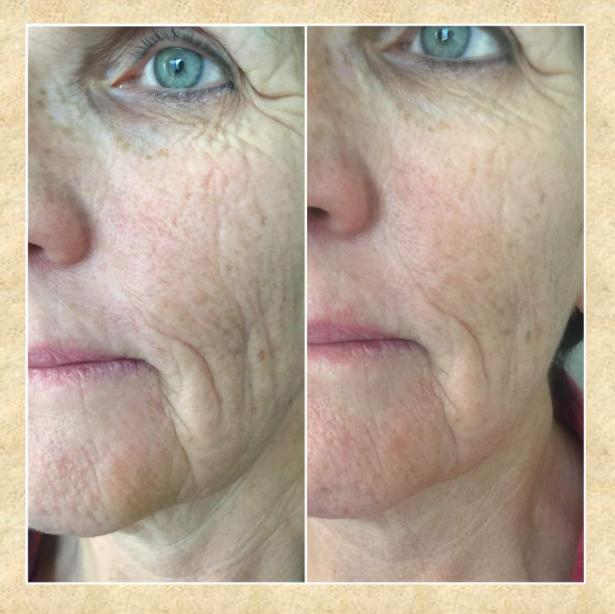

59 yr old Patient Before & After 4 Procell Tx at .5mm

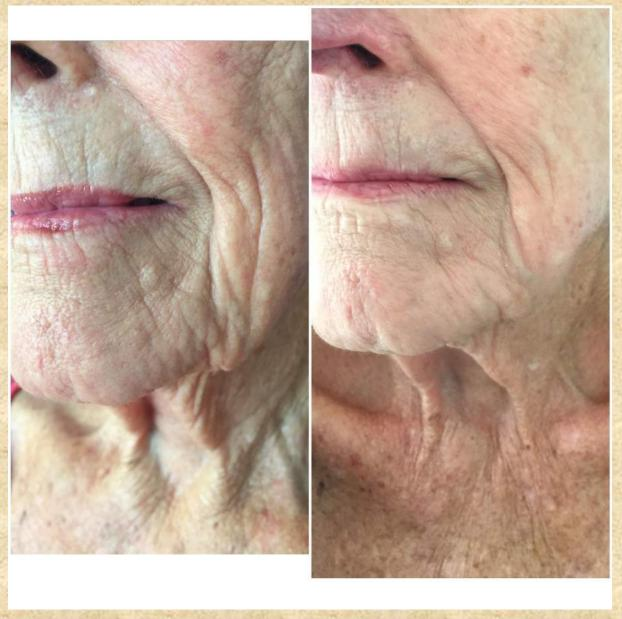

80 yr old Patient Before & After 1 Procell Tx at .5mm

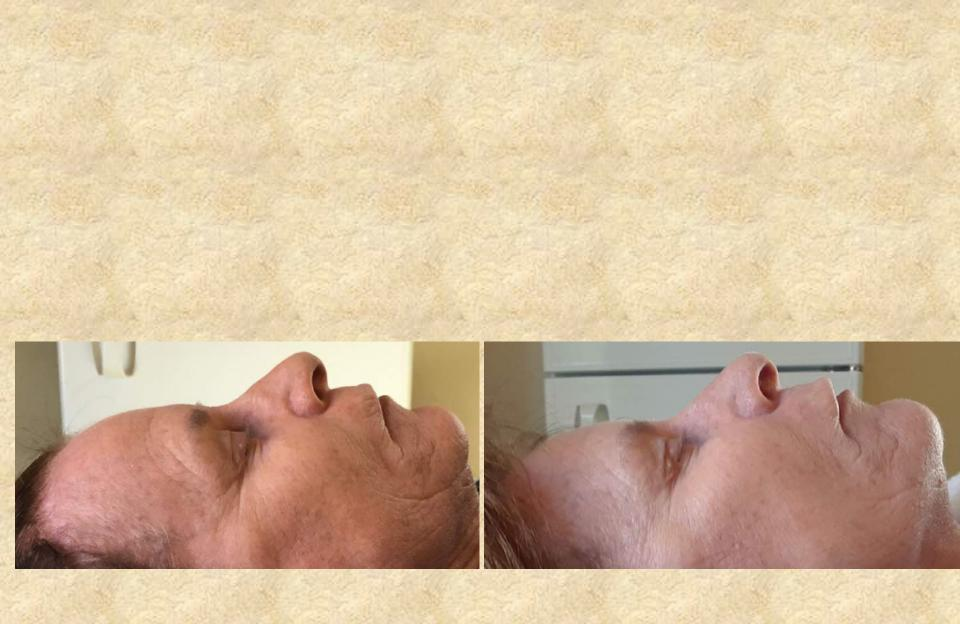

53 yr old Before & After 3 Procell Tx at .25mm

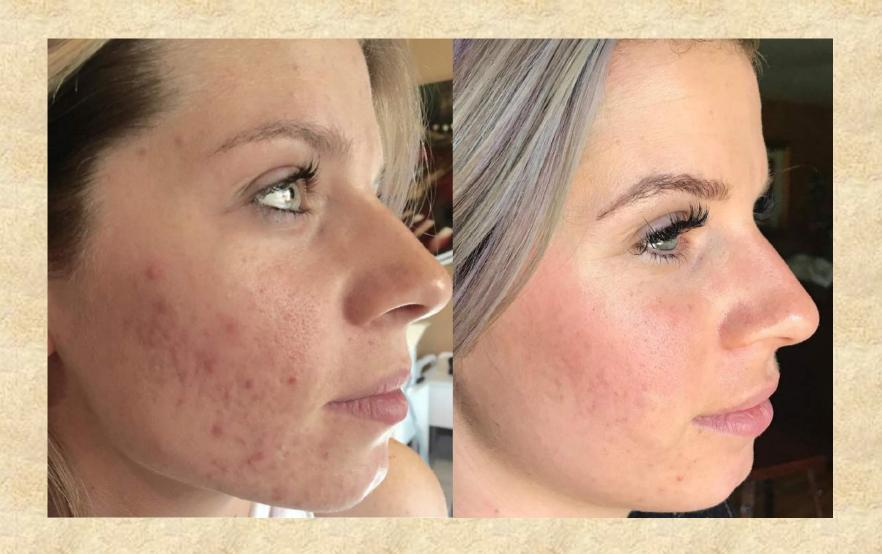

Before & After 4 Procell Tx at 0.5mm

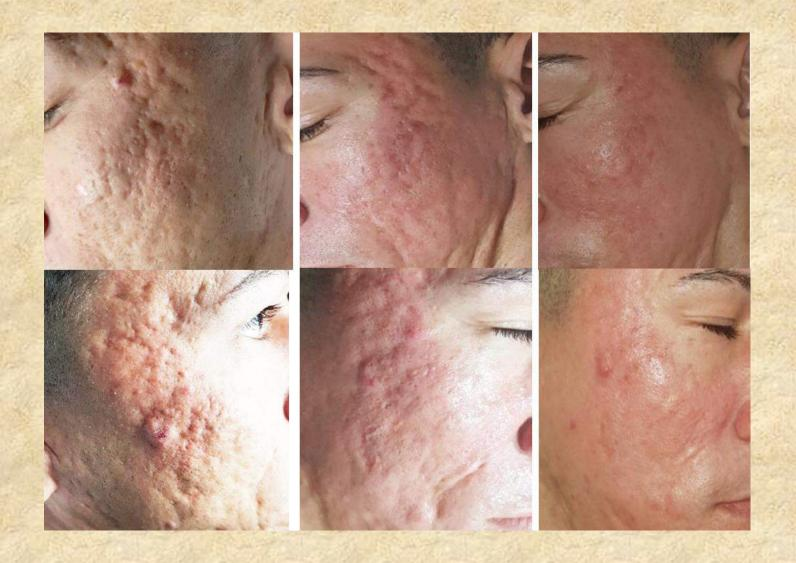

Before & After 6 Procell Tx at .25 to 1mm Courtesy of Shaidy Alicera DY Esthetique Bayamon, Puerto Rico

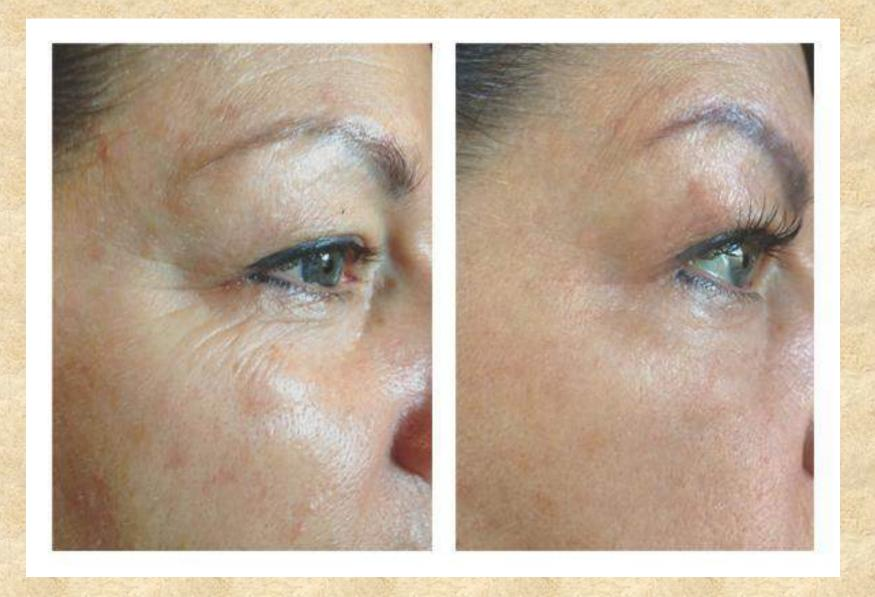

Before & After 5 years of monthly Procell Tx .25 to 0.5mm

Courtesy of Tiffany Brooks – The Lovely Rose Riverside CA

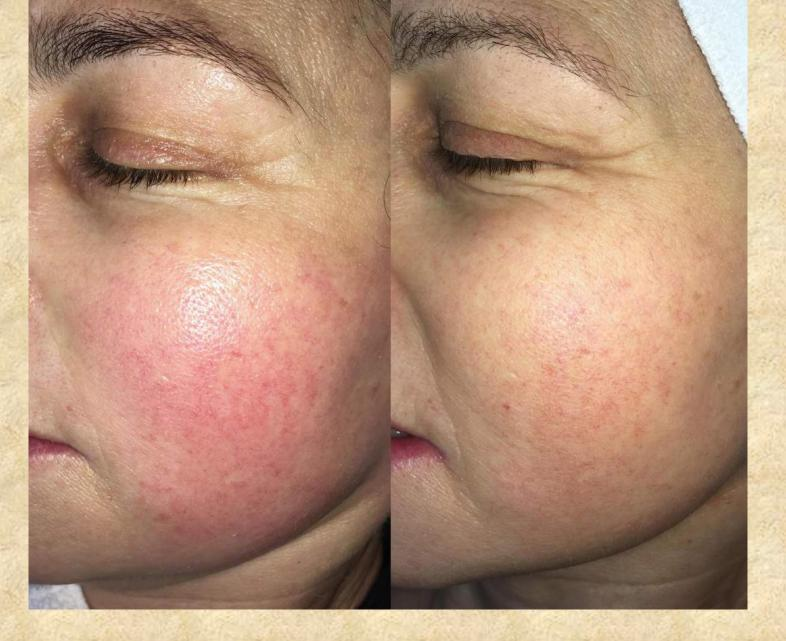

Before & After 5 Procell Tx at .25 - 0.5mm

Courtesy of Blush Skincare Chicago, IL

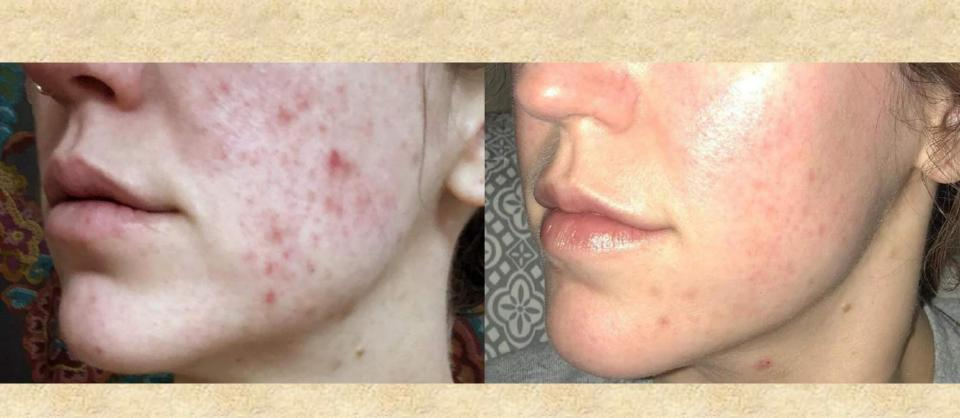

Before & After 1 Procell Tx at .5mm Courtesy of Nancy Betzen, RN - Skin Assist, Denver, CO





61 yr old Before & After (Focused on Neck) 3 Procell Tx at .5mm

Courtesy of Tonya Lissaur - Natural Radiance, Ladera Ranch CA

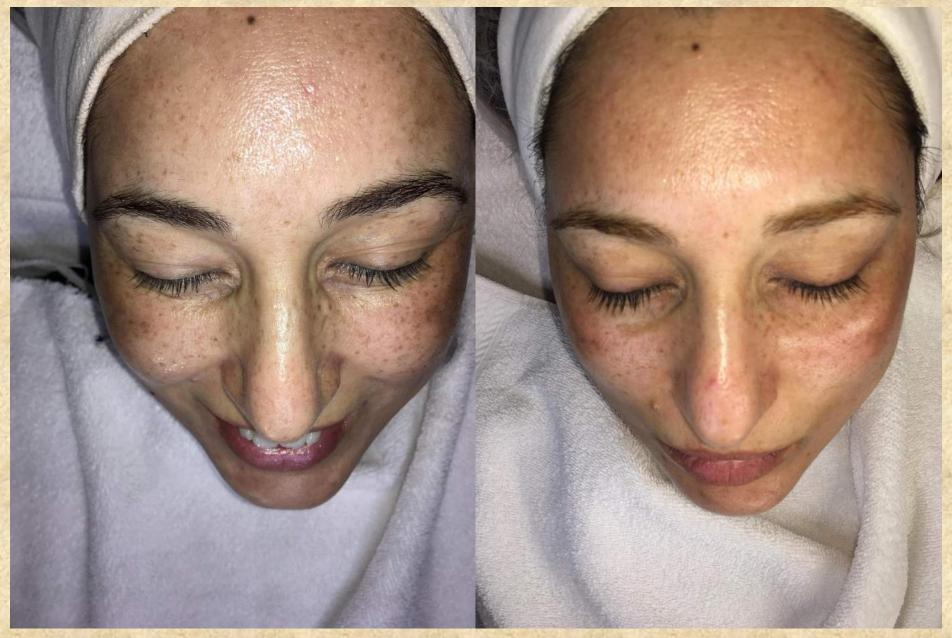

47 yr old Before & After (Focused on Pigment) 4 Procell Tx at .5mm

Courtesy of Blush Skincare Chicago, IL

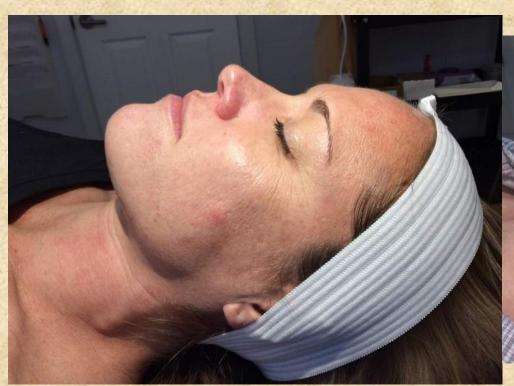

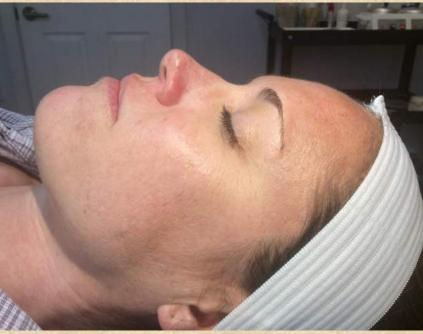

40 yr old Before & After - 4 Procell Tx at .5mm
Courtesy of Corrine Ambrose - The Acne Lab, Longmont CO

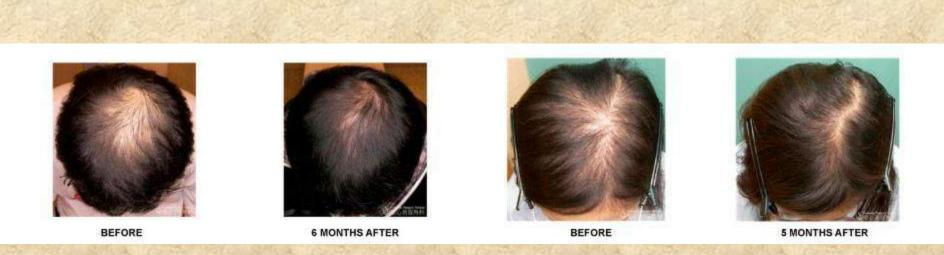

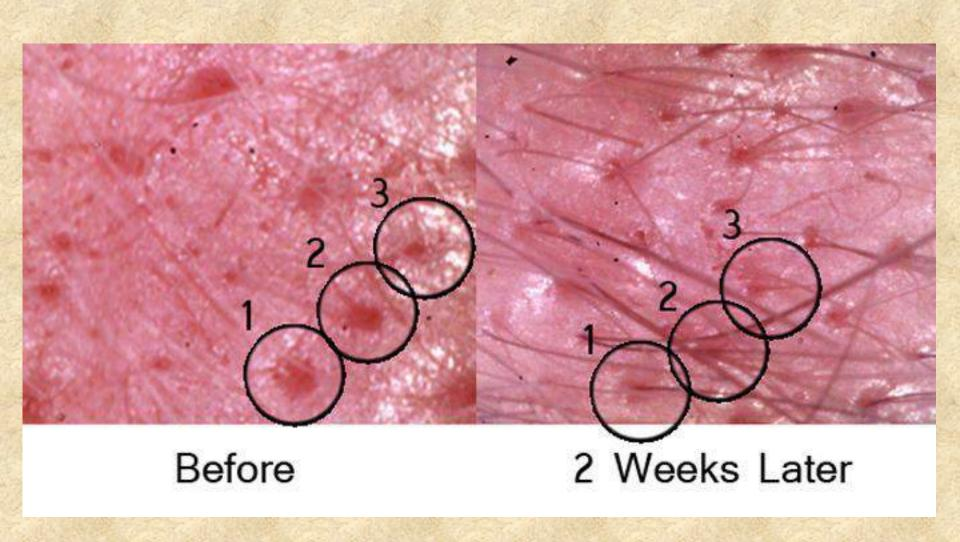

Hair regrowth 2 weeks after 1st Procell Tx with ProCell Hair Regrowth Solution

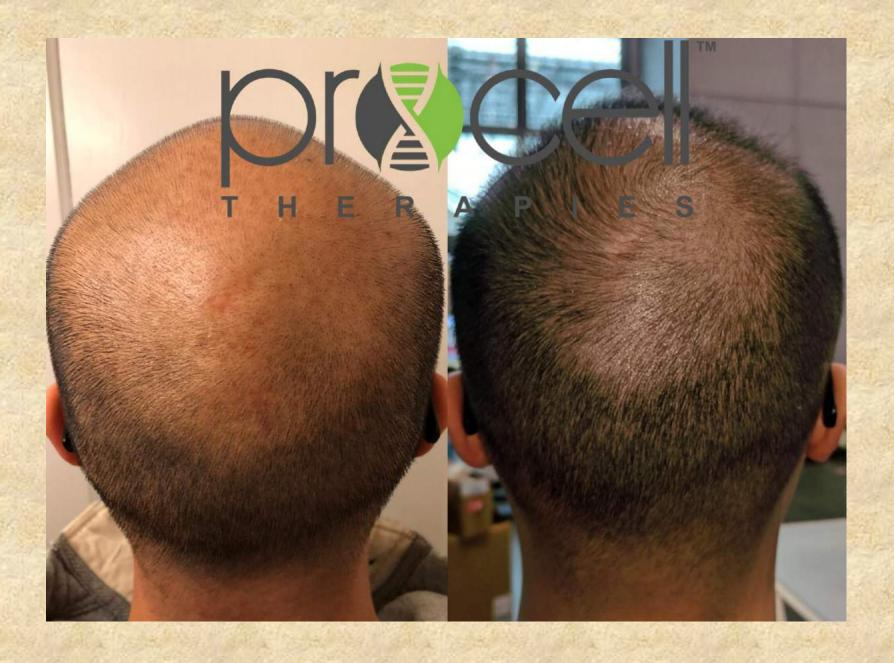

Hair regrowth 1 week after 5 weekly Procell Tx with ProCell Hair Regrowth Solution